



EFFECT OF HEAVY METALS ON THE HISTOPATHOLOGY OF GILL AND BRAIN OF FRESH WATER FISH, *LABEO ROHITA*

M. Ilavazhahan¹, R.Tamilselvi² and Jhayesh Ilavazhahan³

¹Department of Advanced Zoology& Biotechnology, Sir Thyagaraya College, Chennai- 600 021, India.

² P.G. Department of Chemistry, Bharathi Women's College, Chennai-600 108, India.

³Spartan Health Sciences University, St. Lucia

Article History: Received 25th December 2017; Accepted 27th February 2017; Published 13th March 2017

ABSTRACT

Histopathological effect of acute concentrations of heavy metals such as copper sulphate and, ferrous sulphate were studied. Results revealed extensive histopathological abnormalities in the internal structure of gills and brain of *Labeo rohita* exposed to copper and ferrous sulphate in contrast to that of control fish, showing the severity of heavy metal toxicity.

Keywords: *Labeo rohita*, Copper sulphate, Ferrous Sulphate, Histopathology, Gill, Brain.

INTRODUCTION

Human activities destroy the natural world and its biota at an ever increasing rate. Of all our natural resources, water is the most precious. Pollution is an undesirable change in the physical, chemical or biological characteristics of our land, air or water that may or will harmfully affects human life or that of desirable species. India is rich in inland fisheries resource. But the indiscriminate use of heavy metals causes serious threat to such resources. Freshwater ecosystem consists of a large number of fauna and flora in them. These aquatic organisms are very sensitive to even a slight alteration in the environment. They show a great degree of remarkable changes when the aquatic ecosystem is polluted. As fishes are the major inhabitants of aquatic life, hazards to the fish population are a matter of great concern for fishery industry. The causes for pollution are mostly man-made and therefore the prevention and control measures must be taken as much as possible. Environment being an integrated system, any change in its components would certainly disrupt its homeostasis. Aquatic ecosystem is being continuously exploited indiscriminately as the most convenient waste disposal system. Heavy metals, important constituent of industrial effluents are known pollutants which inflict disorder in aquatic system. Toxicity of a chemical refers to an individual organism's response to a particular dose for a specific period of time.

Toxicity of a substance is known by its capacity to cause adverse effects on the living organisms. Toxic impact may bring about physiological, biochemical or pathological alterations in the organisms; the signs of toxicity may reveal symptoms of illness varying from simple local effects - structural and behavioral (Shivakumar *et al.*, 2005) to complex disorders resulting in mortality. The intoxication includes a sequence of events that start with the exposure of a substance to an organism. Subsequently, the toxic substances are absorbed into the viscera by various routes causing an internal exposure (Tilak *et al.*, 2005). Iron is the fourth most abundant, by weight, of the elements that make up the earth's crust. Common in many rocks, it is an important component of many soils, especially clay soils where it is usually a major constituent. In an aquatic environment, the concentration of toxicants increase in the tissues of organisms due to continued exposure. Such toxicants enter the tissues by different routes and tend to bring about pathological changes due to bio accumulation (Deb and Santra, 1997; Santra and Nasima Bannu, 2000).

The ferrous, or bivalent (Fe⁺⁺), and the ferric, or trivalent (Fe⁺⁺⁺) ions, are the primary forms of concern in the aquatic environment, although other forms may be in organic and inorganic wastewater streams. The ferrous (Fe⁺⁺) form can persist in waters void of dissolved oxygen

*Corresponding Author: Dr. M. Ilavazhahan, Department of Advanced Zoology& Biotechnology, Sir Thyagaraya College, Chennai- 600 021, India, Email: v.m.ilaval95@gmail.com, Mobile: +91 9367772510

and originates usually from groundwater or mines when these are pumped or drained.

In nature, aquatic animals are constantly exposed to toxicants including metallic ions. Concentrations of metals in water are determined by geochemical processes and large scale release into the aquatic environment by human activities. According to Forstner and Wittman (1983) the harmful effects of heavy metals as pollutants result from incomplete biological degradation. Therefore, these metals tend to accumulate in the aquatic environment. Since heavy metals are non-biodegradable, they can be bio accumulated by fish, either directly from the surrounding water or by ingestion of food. Human population growth and industrial development have been the major causes of coastal contamination around the world during recent years (Caussy *et al.*, 2003). The subsequent accumulation of xenobiotic compounds in sediment, seawater or prey organisms has been shown to be directly linked to adverse health in both humans and fish (Ashraf, 2005).

Heavy metals are known to be highly toxic to most organisms and therefore, its input into aquatic medium is an important aspect of environmental pollution. In most waters, the concentrations of heavy metals are very low but aquatic systems associated with out cropping metalliferous loads contain higher concentration of heavy metals. Among the heavy metals, cadmium, lead, mercury, copper, zinc, chromium and nickel are comparatively notorious toxicants and most of their compounds are water soluble and non-degradable. Copper and Iron are the heavy metals, which are used extensively in printing, oil industries, dyeing industries, vulcanization of rubber and in ore extraction. Copper has been used for many years as a chemical tool in freshwater farm ponds as an effective algicide and for parasitic treatment. Copper is an essential element needed for many physiological processes, serving as enzyme activators. But at high concentrations, copper is toxic. Fish are exposed to copper, both in the diet and the external environment.

Exposure to copper can induce stress responses: changes in the fish's ion regulation, olfaction and swimming performance (Boeck *et al.*, 2003; Naskar *et al.*, 2004). At certain concentrations, iron can also be toxic to aquatic life. The most common form of iron in solution in anoxic groundwater is the ferrous ion. Soluble ferrous iron typically enters surface waters from ground waters or mines (or waste deposits and tailings) when they are pumped or drained. Ferrous iron can also be found in the deep waters of stratified lakes with anaerobic hypolimnia. The changes brought about by the stressors may be symptomatic or asymptomatic with signs of changes in the behavior, structural or morphological abnormalities, alterations in the biochemical and physiological profiles or changes at cellular level in the different tissues.

Histopathological investigations have proved to be a sensitive tool to detect direct effects of chemical compounds within target organs of fish in laboratory experiments. The degree of pathological intensity is dependent on the dose and duration of exposure.

Histopathological studies have been conducted to help establish causal relationships between contaminant exposure and various biological responses. Histopathological biomarkers embody tissue lesions arising as a result of a previous or current exposure of the organism to one or more toxins.

This type of study in fish has been to a great extent is handicapped because of the lack of adequate histological literature concerning various fish organs. Hence, the present study has been undertaken to examine the effect of copper and ferrous sulphate on the histopathological changes of gills and brain of *Labeo rohita*.

MATERIALS AND METHODS

Fingerlings of *L. rohita* of relatively same size ranging from (8 to 10 cm) and weight about (5-8 gm) were collected from culture ponds of Bharath Fish Farm, Poondi, Thiruvallur district, Tamil Nadu, India. The fish were oxygen packed in polythene bags and brought to the laboratory with minimal stress during transit. They were released very carefully into the fish tanks half filled with bore well water. They were maintained in the stocking tank and acclimatized before experimentation.

The fish feed was prepared with sieved rice bran, pounded groundnut oil cake, tapioca powder and mineral mixture as followed by Ramaiah (1982). Groundnut oil cake was soaked in distilled water and minced thoroughly before mixing with rice bran, tapioca powder and mineral mixture. The contents after mixing were steam cooked in autoclave at 20 psi for 15 minutes. Pellets were prepared and shade dried at room temperature for 24 hr. and later in hot air oven at 60° C for 48 hr. The pellets were stored in air tight containers. The fish fingerlings were fed daily with pelleted feed at 5% body weight, in two split doses, one in the morning and the other in the evening. The feeding was stopped one day prior to experiment.

The fish without any structural, behavioral and clinical symptoms were chosen for experiments, after careful observation. Fish were divided into groups of ten each and exposed to heavy metal compound Ferrous sulphate and a copper sulphate independently. Preliminary studies were carried out to find out the median lethal concentration LC₅₀ for 24 hour of copper and ferrous to *L. rohita* according to the method of Finney (1971). Fish were then exposed to acute toxicity of the above mentioned metals along with the control fish. At the end of 24 hour, fish from control and experimental medium were sacrificed and gills and brain gently separated for histopathological studies.

RESULTS AND DISCUSSION

To determine LC₅₀ for the different groups based on the cumulative percentage mortality at the end of 96hr of experimentation the standard graphic method was followed. The data was subjected to Probit analysis and slope function test to assess the upper and lower confidence limits. One fourth of LC₅₀ values obtained from the above

experiments was taken as the sub lethal concentration (SLC). With regard to mortality rates, only 10% mortality was noticed at 2 ppm concentration and showed progressive percentage mortality as the concentration of the toxicant increased, with the peak of 100% mortality recorded in the experimental group subjected to 10ppm of the chemical. At 4.0 ppm, only 10% mortality was recorded on the first day of the experiment, but there was steady death rate from 48hr till 96hr with a total tally of 80% cumulative percent mortality by the end of the experimental period. There was a regular mortality rate from 24 hr through 96 hr at 6 and 8 ppm concentration resulting in 90% mortality at the end of the experiment.

On analysis of LC_{50} by arithmetic graphic method, it was found to be 4.8 ppm, which was taken as 96 hr LC_{50} for copper toxicity (Table 1). SLC was calculated as 1.2 ppm being $1/4^{th}$ of LC_{50} value.

In the present study the fish showed characteristic change in behavior when transferred to experimental chambers having different mental. The fishes survived rapidly in the experimental media and all the fish showed swirling movement, swimming on long axis, and frequent surfacing with rapid opercular beat during the 6hr period post inoculation. 30% developed dropsical symptom which increased to 100% in 48hr. Reddening at the lateral sides of the belly was observed in 20% of the fish. Morbidity developed in 30% of the fish which exhibited feeble opercular beat and the fish tended to lie at the bottom on its lateral side. The fish showed uncoordinated swimming activity, loss of reflexes, loss of balance and erratic swimming activity with occasional darting movement. During the experimentation period, 30% of the fish showed feeble opercular movement or floated upside down gasping and struggling to breath, which is in apparent with the studies of Lohar (2000) and Anitha Kumari, (1998).

The histopathological observations were made from gill, brain of the control and experimental groups which were exposed to the toxicants for 24hr under independent toxicity experiments. Fish were killed and the tissues (gill and brain) were fixed in 10% neutral buffered formalin. The fixed tissues were dehydrated in an increasing gradient of alcohol (70, 80, 90, and 100%) for 30 min each and were eventually dried in acetone, and cleared in xylene for 30min. The tissues were then infiltrated by embedding in molten wax and sectioned at 8μ . The paraffin sections were then mounted on a slide, stained with haematoxylin and counterstained with eosin.

To study the pathogenicity of various toxicants, the section of tissues were observed under microscope and the conditions in different tissues were photographed at lower and higher power of magnification using Nikon micro photographic equipment.

No fish died during the acclimation period before toxicant exposure, and no fish died during toxicity tests. Tissue sections of organs like brain and gill of fingerlings treated with both toxicants independently are observed for histopathological conditions. In fish, gill is the first organ to which any pollutant comes into contact. Fish gill is very

sensitive to changes in the composition of the environment and is an important indicator of waterborne toxicants. Consequently, injury to gill epithelium is a common response observed in fish exposed to a variety of contaminants.

The severity of damage to the gills depends on the concentration of the toxicant and the period of exposure. The gill arches of *L. rohita* in the control group showed normal arrangement pattern of primary and secondary lamellae. The arches contain primary lamellae. Projecting on the lateral sides of primary lamellae are the secondary lamellae (Figure 2). The entire mass of primary lamellae is covered by stratified squamous epithelium. The surface of the secondary lamellae is covered with a delicate layer of a simple squamous epithelium that is the active exchange pillar cells. In the core of the primary lamellae is a rigid mass of cartilaginous tissues around which are traces of vascular channels. The chloride cells are more frequent at the base of the secondary lamellae.

Varied morphological changes occurred in the gill tissue of the treated fingerlings and the gill exhibited marked alterations in their epithelia (Figure 3 & 4). The epithelium was no longer continuous, particularly the more delicate respiratory lamellae. Thus, there was fusion at adjacent secondary lamellae as a result of hyperplasia. Oedema at the secondary lamellae and swelling of the epithelia cells were observed. The pillar cells have been altered and blood spaces expanded. There is a severe hyperplasia with profound oedematous changes characterized by epithelial detachment. The elongated secondary lamellae with club-like structures were the other pathological changes observed in the histological sections of gills of the fingerlings treated with two toxicants.

The nutritional gill disease consists of lamellar epithelial hyperplasia with eventual fusion of secondary lamellae near the tips of gill filaments (Lohar, 2000). Circulatory anomalies and haemorrhage were also manifested in affected gills with an indication by severe congestion of blood spaces by erythrocytes. Sometimes presence of leukocytes particularly in the lamellae can be together with the presence of mucin, depicting an inflammatory reaction (Elahee and Bhagwant, 2006). Histological evidence in the present study is in conformity with the work of Veena Sakthivel and Gaikwad (2002). Brain revealed generalized congestion and dilation of meningeal vessels along with infiltration of mononuclear cells. The major histological changes, observed in the toxicant treated brain of the fish were degeneration of granular and molecular layer. Vacuolization and necrosis of the brain cells was observed (Figure 6 & 7). Other pathological changes observed in the brain of exposed fish include degeneration of nerve cells, atrophy, dissolution of nissel bodies, swelling of the axon, and cellular damage in the interior and posterior regions.

The major histological changes observed in the heavy metals treated brain of the fish showed degeneration of granular and molecular layer, cellular damage in the interior and posterior regions of the brain, degeneration of

the nerve cells, vacuolization and necrosis of the brain cells. Anita Kumari (1998) has made similar observations which are in conformity with the present study on the brain of *L. rohita*.

Brain revealed generalized congestion and dilation of meningeal vessels along with infiltration of mononuclear cells. Other pathological changes observed in the brain of exposed fish include atrophy, necrosis and dissolution of nissel bodies, swelling of the axon and vacuolization of the myelin sheath of the nerve fibres.

Histopathological changes in the brain are

characterized by vacuolation of brain parenchyma and moderate swelling of pyramidal cells of the cerebrum. Vacuolation may have been due to glycolysis leading to micorsomal and mitochondrial dysfunctions. Loss of Nissel substances and glial cell reaction, with evidence of glial nodule formation in places, was proof of the neurotoxic nature of the chemical.

From the above observations it is clear that the gills are more affected than the brain. Among the two heavy metals studied the effect of copper on the gills and the brain is more pronounced when compared to ferrous.

Table 1. Determination of 96 hr. LC₅₀ for copper sulphate in *L.rohita*.

Conc. (ppm)	Percentage mortality				Cumulative % mortality
	1 Day	2 Day	3 Day	4 Day	
2	0	0	0	1	10
4	0	1	5	2	80
6	1	3	5	0	90
8	1	8	0	0	90
10	10	0	0	0	100

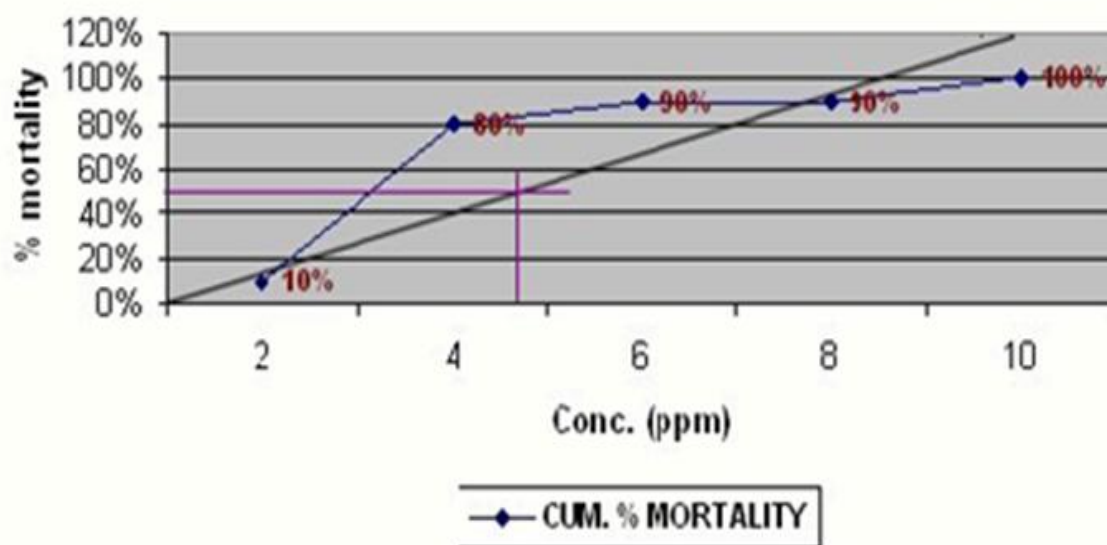

Figure 1. 96 hr LC₅₀ for copper sulphate.

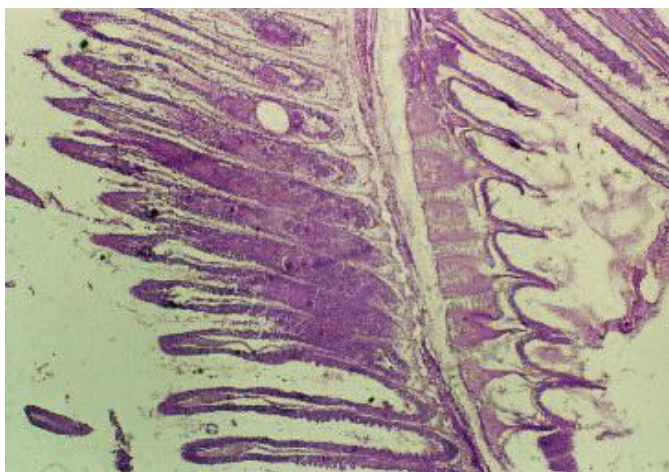

Figure 1. Histological structure of control gill.

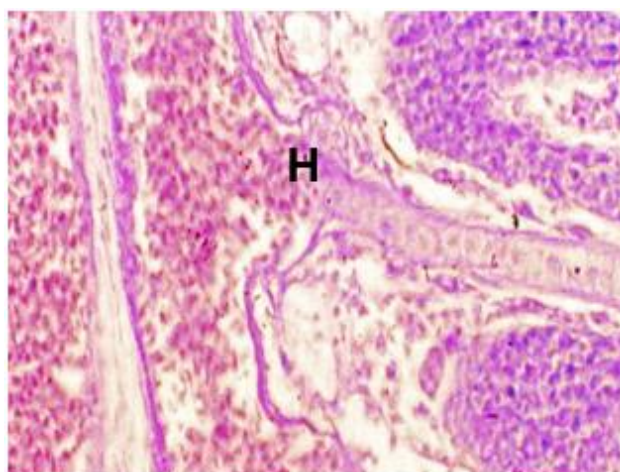

Figure 2. Gill treated with ferrous sulphate (Haemorrhage).

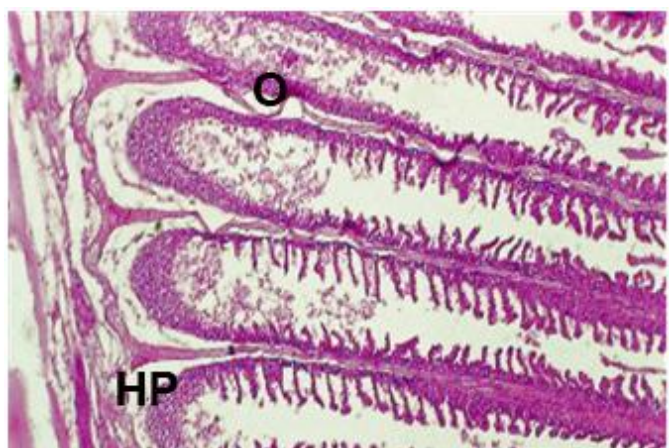

Figure 3. Gill treated with copper sulphate (O-Oedema, HP-Hyperplasia).

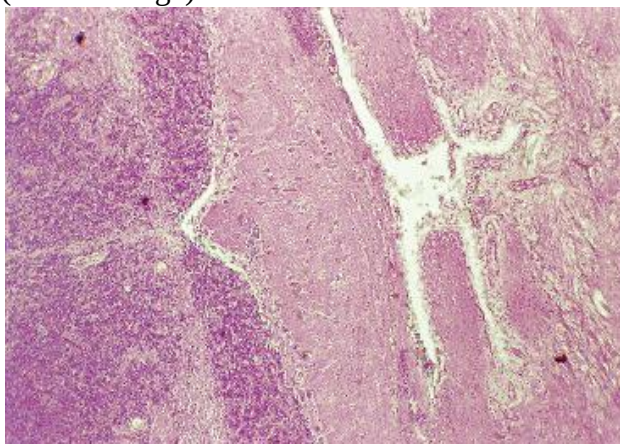

Figure 4. Histological structure of control brain.

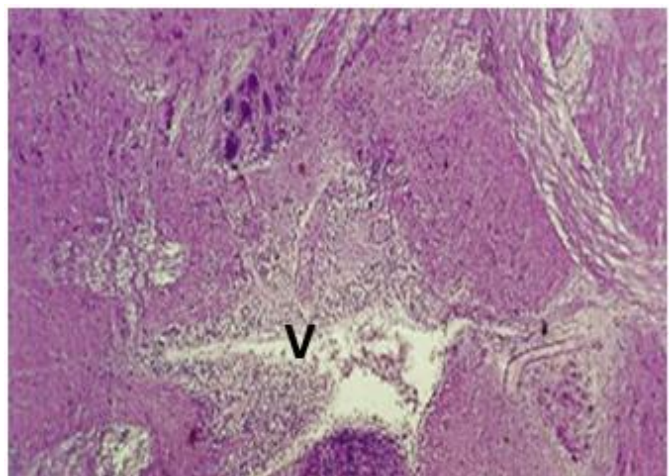

Figure 5. Brain treated with Ferrous sulphate (V-Vacuolization).

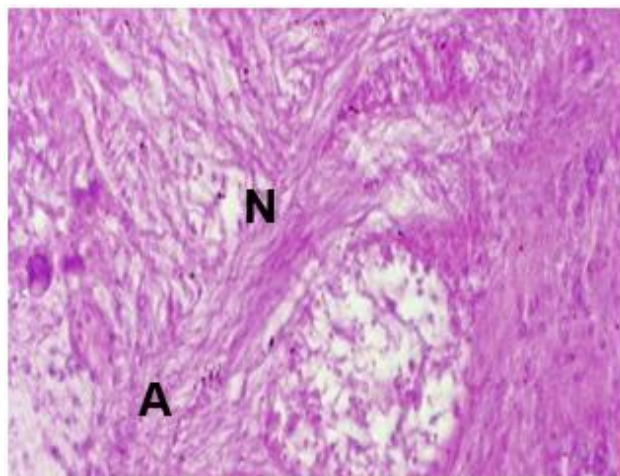

Figure 6. Brain treated with Copper sulphate (A-Atrophy, N-Necrosis).

CONCLUSION

The results of the present study point to the fact that the toxins of pollutants definitely affect the aquatic life of the fresh water fish. The problem can be more serious in the fish culture farms as the culture ponds are invariably located in or near the agricultural land, which were already loaded with toxic residues of all kinds. Added to this if the ground water used is also equally polluted with contaminants and pathogenic flora and fauna, the problem becomes compounded, with simulated experimental conditions as in the laboratory. Hence, a scientific method of detoxification is essential to improve the health of these economically important fish and reduce the losses caused by anthropogenic stress.

ACKNOWLEDGMENT

The authors express sincere thanks to the Principal and HOD of Advanced Zoology & Biotechnology, Sir Thyagaraya College for the facilities provided to carry out this research work.

REFERENCES

- Anitha Kumari, S., 1998. Effect of water pollution on LDH isoenzymes in fish from Hussain Sagar Lake, Hyderabad. A.P. Ph.D. Thesis, Osmania University, Hyderabad.
- Ashraf, M., 2005. Accumulations of heavy metals in kidney and heart tissues of *Epinephelus microdon* fish from the Arabian. *Gulf. Environ. Monit. Asses.*, 101, 311-316.
- Boeck, D.R., Dewachter, G., Ulaeminck, A. and Blust, R., 2003. Effect of cortisol treatment and a sublethal copper exposure on copper uptake and heat shock protein levels in common carp *Cyprinus carpio*. *Environ. Toxicol. Chem.* 22, 1122-1126.
- Causy, D, Gochfeld, M. and Gurzau, E., 2003. Lesions from case studies of metals investigating exposure, bioavailability, and risk. *Ecotoxicol. Environ. Safety*, 56, 45-51.
- Deb, S.C. and Santra, S.C., 1972. Bioaccumulation of metals in fishes: An *in vivo* experimental study of sewage fed ecosystem. *Environ.*, 17(1), 27-33.
- Elahee, K.B. and S. Bhagwant, 2006. Hematological and gill histopathological parameters of three Tropical fish species from a polluted Lagoon on the West Coast of Mauritius. *Ecotox. Environ. Safety*, 1-11.
- Finney, D.J., 1971. Probit Analysis - A Statistical Treatment of the Sigmoid Response Curve. Cambridge University Press, London.
- Forstner, U. and Wittmann, G.T.W., 1983. Metal pollution in the aquatic environment. 2nd ed. Springer Verlag, New York. P486.
- Lohar, P.S., 2000. Comparative toxicity of four heavy metals in freshwater fishes. *J. Aqua. Biol.* 15(1/2), 95-98.
- Naskar, N. Sen, S. and Firoz Ahmad, M., 2004. Physiological response of an air breathing teleost, *Clarias batrachus* (Linn.) to sub lethal Aluminium toxicity in acidic soft water. *Proc. Zool. Soc. Calcutta*. 57(1), 29-33.
- Ramaiah, N., 1982. Bacterial diseases of Indian Major Carps and effects of chemotherapeutic drugs on the host and pathogen. M.F.Sc., Thesis. Coll. Fish., Mangalore.
- Santra, S.C. and Nasima Bannu, 2000. Heavy metal accumulation in fish an assessment in sewage fed aqua farm of east Calcutta, India, Biodiversity and Environment. Pro. National seminar on Environmental Biology, Visva Bharathi University, Santinikethan, India, pp. 35-37.
- Shivakumar, R., Mushigeri, S.B. and Davie, M., 2005. Effect of Endosulfan to freshwater fish *Ctenopharyngodon idellus*. *J. Ecotoxl. Environ. Monit.*, 15, 113-116.
- Tilak, K.S., Veeraiah, K. and Koteswara Rao, 2005. Histopathological changes observed in the Gill, Liver, Brain and Kidney of the Indian Major Carp *Cirrhinus mrigala* exposed to Chlorpyrifos. *Poll. Res.*, 24(1), 101-111.
- Veena Sakthivel and Gaikward, S.A. 2002. Tissue histopathology of *Gambusia affinis* (Baird and Girard) under dimecron toxicity. *Ecol. Env. Cons.*, 8(1), 27-33.